Annals of Nuclear Medicine Vol. 18, No. 2, 161-163, 2004

A case of renal pelvic tumor visualized by ¹⁸F-FDG-PET imaging

Naoto WATANABE,* Hiroshi KATO,* Masashi SHIMIZU,* Kyo NOGUCHI,* Yuichi KAMISAKI,* Hideki Fuse,** Ichiro Matsunari,*** Kinichi Hisada*** and Hikaru Seto*

Departments of *Radiology and **Urology, Toyama Medical and Pharmaceutical University ***Medical and Pharmacological Research Foundation

¹⁸F fluorodeoxyglucose positron emission tomography (¹⁸F-FDG PET) imaging is a useful modality in detecting various tumors, including renal cell carcinoma. We evaluated a patient with renal pelvic tumor (transitional cell carcinoma) with multiple metastases using ¹⁸F-FDG PET imaging and detected abnormal increased uptake of a right renal pelvic tumor extending to the renal cortex with liver metastasis and paraaortic lymph node metastases. These results suggest that ¹⁸F-FDG PET imaging may be useful in detecting primary and metastatic lesions of renal pelvic tumor (transitional cell carcinoma).

Key words: ¹⁸F-FDG PET, renal pelvic tumor, transitional cell carcinoma, tumor imaging

INTRODUCTION

TRANSITIONAL CELL CARCINOMA of the upper urinary tract is an uncommon disease. It is estimated that renal pelvis tumors constitute less than 1% of all urinary tract tumors.¹ Radiological imaging plays a critical role in detection, evaluation, and disease monitoring.²

¹⁸F fluorodeoxyglucose (¹⁸F-FDG) has been demonstrated to have affinity for a variety of malignant tumors.³ Tumor uptake of ¹⁸F-FDG in renal cell carcinoma⁴ and bladder cancer⁵ was reported. ¹⁸F-FDG may accumulate in renal pelvic tumor. However, to our knowledge, tumor uptake of ¹⁸F-FDG in renal pelvic tumor (transitional cell carcinoma) has not been described in detail.

In this paper we describe our attempt to detect primary and metastatic lesions in a patient with renal pelvic tumor (transitional cell carcinoma) using ¹⁸F-FDG PET.

CASE REPORT

A 77-year-old man was admitted with low abdominal

E-mail: nw31456@ms.toyama-mpu.ac.jp

pain. Physical examination showed a hard mass in the right abdomen. Urinary examination revealed macroscopic hematuria. CT was performed to evaluate the palpable mass in the right abdomen. Enhanced CT revealed a hypo-enhanced pelvic tumor extending to the renal cortex with multiple enlarged lymph nodes in the bilateral paraaortic areas and a small nodule in the liver (Fig. 1). Transitional cell carcinoma was proven by biopsy from the renal pelvic tumor, which was noted on enhanced CT.

¹⁸F-FDG PET imaging was also performed. We obtained PET scans with a Siemens EXACT HR⁺ scanner (Siemens/CTI, Knoxville, TN, USA). We asked a patient to fast for 6 h beforehand. A whole-body acquisition started 60 min after injection of 185 MBq ¹⁸F-FDG. Emission data were collected at 5 min per bed position for 45 min with no attenuation collection. ¹⁸F-FDG PET findings were visually correlated with those of subsequent CT. ¹⁸F-FDG PET imaging revealed abnormal increased uptake of the right renal pelvic tumor extending to the renal cortex with liver metastasis and paraaortic lymph node metastases (Fig. 2).

DISCUSSION

Primary tumors of the renal pelvis are uncommon. Transitional cell carcinoma accounts for approximately 90% of all cancers of the renal pelvis. Eighty-five to 95% of

Received August 4, 2003, revision accepted December 26, 2003.

For reprint contact: Naoto Watanabe, M.D., Department of Radiology, Toyama Medical and Pharmaceutical University, Sugitani 2630, Toyama 930–0194, JAPAN.

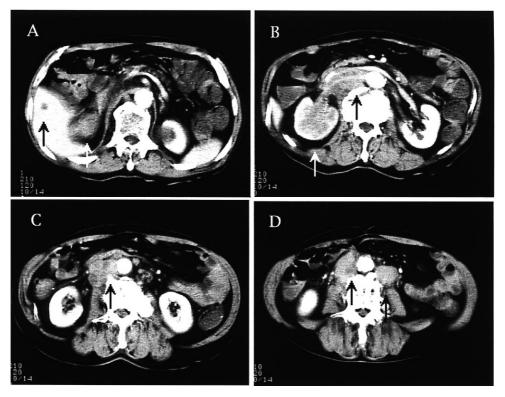

Fig. 1 Enhanced CT revealed a hypo-enhanced right pelvic tumor extending to the renal cortex (*white arrows* in A and B) with liver metastasis (*black arrow* in A) and paraaortic lymph node metastases (*black arrows* in B, C, and D).

uroepithelial carcinomas are transitional cell tumors, approximately 10% are squamous cell carcinomas, and less than 1% are adenocarcinomas. The clinical presentation of transitional cell carcinoma of the renal pelvis is non-specific making the radiologic evaluation critical for both initial detection and subsequent evaluation and disease monitoring.² CT provides excellent detail of the kidney and urinary tract. CT is also useful in determining the site of origin of a lesion. Differentiation of transitional cell carcinoma from renal cell carcinoma is aided by the less marked enhancement of a transitional cell tumor as opposed to hypervascular renal tumors.² In our case, a renal pelvic tumor with multiple metastases was noted on enhanced CT.

¹⁸F-FDG has been demonstrated to have affinity for a variety of malignant tumors.³ Recently Ramdave et al. reported that ¹⁸F-FDG PET accurately detected local disease spread and metastatic disease in patients with renal cell carcinoma. They suggested that ¹⁸F-FDG PET may have a role in the diagnostic evaluation of patients with renal cell carcinoma preoperatively and staging of metastatic disease.⁴ Kosuda et al. showed the feasibility of ¹⁸F-FDG PET for transitional cell carcinoma of the bladder.⁵ These results suggested that ¹⁸F-FDG may accumulate in transitional cell carcinoma of the renal pelvis. To our knowledge, only one case of ¹⁸F-FDG tumor uptake in renal pelvic tumor has been described in pilot

human studies.6

¹⁸F-FDG PET imaging was performed in a patient with renal pelvic tumor with liver metastasis and paraaortic lymph node metastases detected on CT. The excretory route of ¹⁸F-FDG in the urine results in physiological distribution of ¹⁸F-FDG in the kidney and collecting system, making the detection of renal tumors more challenging than that of tumors located elsewhere.⁷ It has been shown that the visual correlation of PET with CT can improve the accuracy of PET alone.8 In our case, abnormal increased uptake of ¹⁸F-FDG in renal pelvic tumor, liver metastasis and paraaortic lymph node metastases was demonstrated clearly with visual correlation of PET with CT. Moreover, Ma et al. reported that an additional 3 hour scan is helpful for the detection of paraaortic lymph node metastases.⁹ However, in our case delayed scan was not performed.

CONCLUSION

We succeeded in demonstrating uptake by a renal pelvic tumor (transitional cell carcinoma) with liver metastasis and paraaortic lymph node metastases using ¹⁸F-FDG PET imaging. These results suggested that ¹⁸F-FDG PET imaging may be a useful modality to detect primary and metastatic lesions of renal pelvic tumors (transitional cell carcinoma).

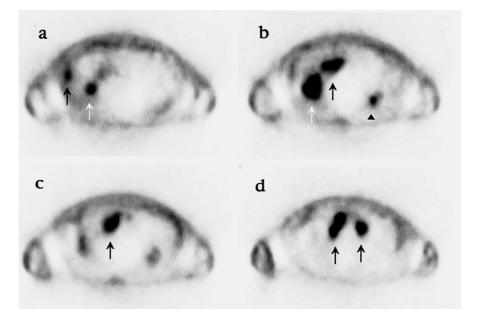

Fig. 2 Axial images of ¹⁸F-FDG PET obtained at same levels as A, B, C, and D respectively, revealed abnormal increased uptake of the right renal pelvic tumor extending to the renal cortex (*white arrows* in a and b) with liver metastasis (*black arrow* in a) and paraaortic lymph node metastases (*black arrows* in b, c and d). Physiological uptake of the left renal pelvis was shown (*arrowhead* in b).

ACKNOWLEDGMENT

The authors wish to thank John S. Gelblum for his kind assistance in preparing the manuscript.

REFERENCES

- Catalona WJ, Messing EM. Urothelial tumors of the renal pelvis and ureter. In: Walsh PC, Retic AB, Vaugham ED, et al., eds. *Campbell's urology*, *7th ed*. Philadelphia; WB Saunders, 1988: 2383–2410.
- 2. Leder RA, Dunnick NR. Transitional cell carcinoma of the pelvicalices and ureter. *AJR* 1990; 155: 713–722.
- 3. Strauss LG, Conti PS. The applications of PET in clinical oncology. *J Nucl Med* 1991; 32: 623–648.
- 4. Ramdave S, Thomas GW, Berlangieri SU, Bolton DM, Davis I, Danguy HT, et al. Clinical role of F-18 fluorodeoxyglucose positron emission tomography for detection and management of renal cell carcinoma. *J Urol* 2001; 166: 825–830.
- 5. Kosuda S, Kison PV, Greenough R, Grossman HB, Wahl

RL. Preliminary assessment of fluorine-18 fluorodeoxyglucose positron emission tomography in patients with bladder cancer. *Eur J Nucl Med* 1997; 24: 615–620.

- Wahl RL, Harney J, Hutchins G, Grossman HB. Imaging of renal cancer using positron emission tomography with 2deoxy-2-(¹⁸F)-fluoro-D-glucose: pilot animal and human studies. *J Urol* 1991; 146: 1470–1474.
- Hubner HF. Gynecologic and genitourinary. Wahl RL, ed. *Principles and Practice of Positron Emission Tomography*. Philadelphia, USA; Lippincott Williams & Wilkins, 2002: 234–245.
- Vansteenkiste JF, Stroobants SG, Dupont PJ, De Leyn PR, De Wever WF, Verbeken EK, et al. FDG-PET scan in potentially operable non-small cell lung cancer: do anatometabolic PET-CT fusion images improve the localisation of regional lymph node metastases? The Leuven Lung Cancer Group. *Eur J Nucl Med* 1998; 25: 1495–1501.
- Ma SY, See LC, Lai CH, Chou HH, Tsai CS, Ng KK, et al. Delayed ¹⁸F-FDG PET for detection of paraaortic lymph node metastases in cervical cancer patients. *J Nucl Med* 2003; 44: 1775–1783.